

Volume 9 No. 1
April 2020
e-ISSN: 2460-8742
p-ISSN: 2722-712X



JOINTS

JOURNAL ORTHOPAEDI AND TRAUMATOLOGY SURABAYA



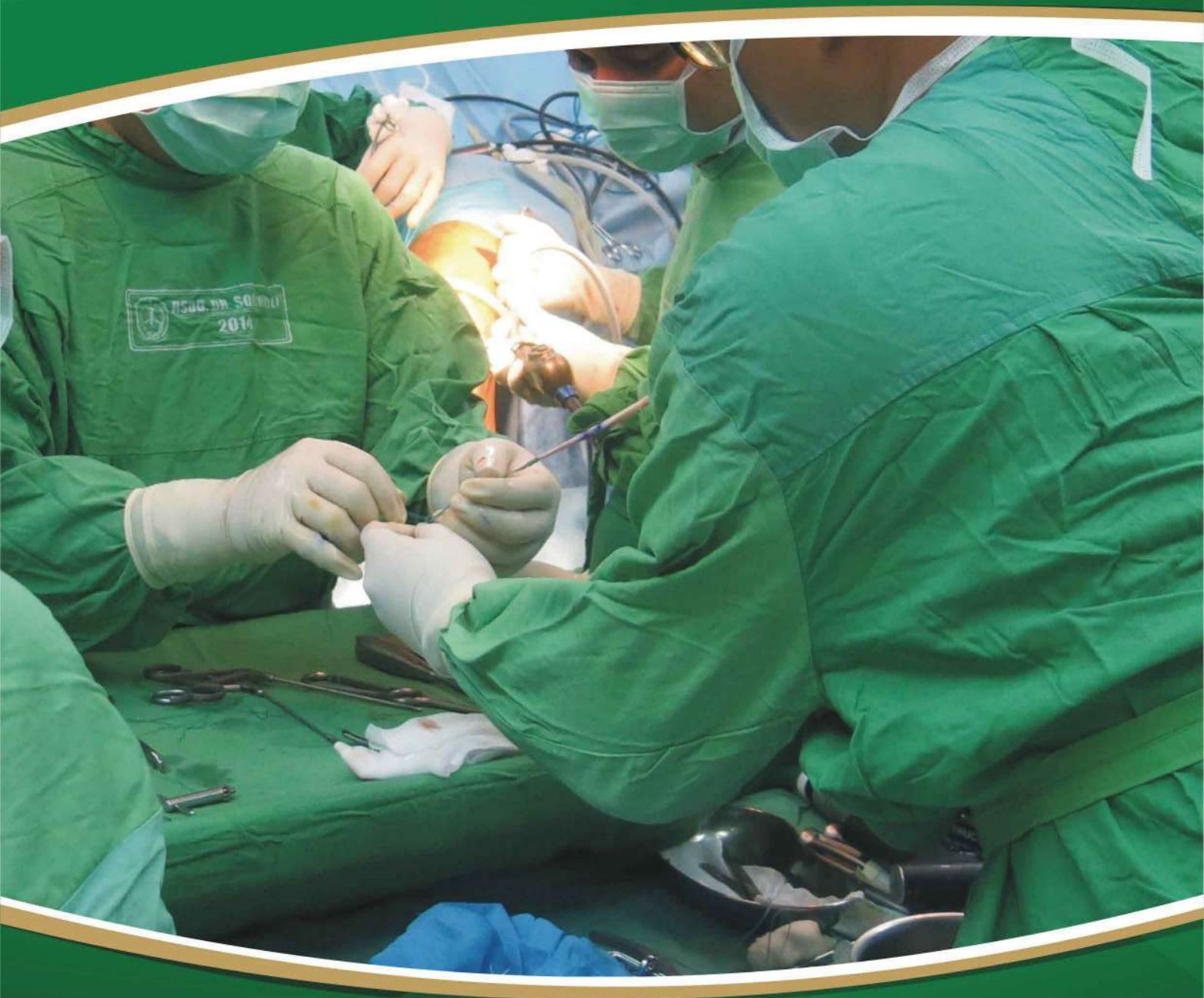

Departement Orthopaedic & Traumatology
Faculty of Medicine Airlangga University - Dr. Soetomo General Hospital Surabaya

EDITORIAL TEAM

Volume 9 No.1 2020

EDITOR-IN-CHIEF*Lukas Widhiyanto, MD., Universitas Airlangga, Surabaya, Indonesia***SECTION EDITOR***Andre Triadi Desnantyo, MD., Universitas Airlangga, Surabaya, Indonesia**Primadenny Ariesa Airlangga, MD., MH., Universitas Airlangga, Surabaya, Indonesia**Sulis Bayu Sentono, MD., MH., Universitas Airlangga, Surabaya, Indonesia**Jeffry Andrianus, MD., Universitas Airlangga, Surabaya, Indonesia**Pramono Ari Wibowo, MD., Universitas Airlangga, Surabaya, Indonesia**Kukuh Dwiputra Hernugrahanto, MD., Universitas Airlangga, Surabaya, Indonesia***EDITORIAL BOARD***Prof. Ismail Hadisoebroto Dilogo, MD., Ph.D, Universitas Indonesia, Jakarta, Indonesia**Mohammad Rizal Chaidir, MD., MHL., MHM., Ph.D, Universitas Padjajaran, Bandung, Indonesia**Anung Budi Satriadi, MD., Universitas Sebelas Maret, Solo, Indonesia**Yoyos Dias Ismiarto, MD., MH., PhD., Universitas Padjajaran, Bandung, Indonesia**Yudha Mathan Sakti, MD., Universitas Gadjah Mada, Yogyakarta, Indonesia**Phedy, MD., Fatmawati Central General Hospital, Jakarta, Indonesia***ASSISTANT EDITOR***Agrippina Waya Rahmaning Gusti, B. Eng, M. Eng, Universitas Airlangga, Surabaya, Indonesia**Agisa Prawesti, B. Eng., Universitas Airlangga, Surabaya, Indonesia*

TABLE OF CONTENTS

Research Article

- Evaluation of polymorphonuclear immune cells in biocompatibility test DFLP sponge cartilage scaffold, adipose derived MSC and secretome with cartilage injection model 1-8
Brilliant Citra Wirashada, Dwikora Novemberi Utomo, Lukas Widhiyanto
- The clinical and radiological outcome of bovine hydroxyapatite (bio hydrox) as bone graft 9-16
Arifin Arifin, Ferdiansyah Mahyudin, Mouli Edward
- Stand-alone cervical cage for cervical radiculopathy: a retrospective study 17-21
I Ketut Martiana, Reyner Valiant Tumbelaka

Case Report

- Congenital pseudoarthrosis tibia in child with neurofibromatosis type 1 treated with the combined vascularized fibular graft and elastic stable intramedullary nail (ESIN) 22-28
Sulis Bayusentono, Trixie Brevi Putri
- Repair of sciatic nerve lesion augmented with amnion membrane composite and mesenchymal stem cell 29-33
Heri Suroto, R. Taufan Mulyo Wibisono